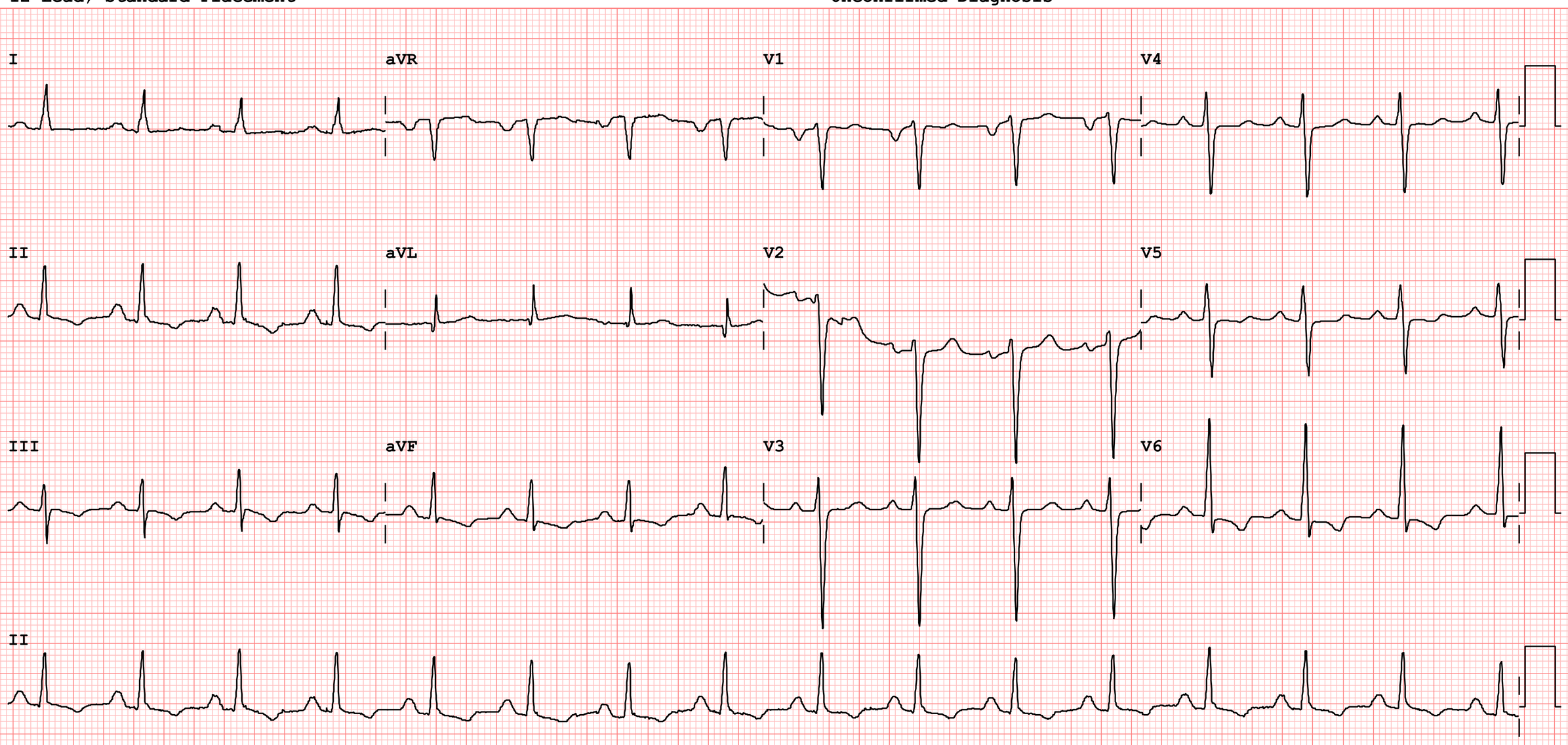
VANGALA SRAVAN KUMAR 22/03/2021 11:23:52

37 Years Male SRINIVASA HEART CENTRE,HNK,WGL.

Rate	93	. SINUS RHYTHM.....normal P axis, V-rate 50- 99
RR	645	. LEFT ATRIAL ENLARGEMENT.....P, P'>60mS, <-0.15mV V1
PR	179	. ABNORMAL R-WAVE PROGRESSION, LATE TRANSITION.....QRS area<0 in V5/V6
QRSD	102	. NONSPECIFIC T ABNORMALITIES, INFERIOR LEADS.....T <-0.10mV, II III aVF
QT	345	. BASELINE WANDER IN LEAD(S) V2
QTcB	430	
QTcF	399	
--AXIS--		
P	60	
QRS	47	
T	-85	

- ABNORMAL ECG -

12 Lead; Standard Placement Unconfirmed Diagnosis



Device: Speed: 25 mm/sec Limb: 10 mm/mV Chest: 10.0 mm/mV F 60~ 0.15-150 Hz 100B CL P?